



**Yashvi M. Patel**

Age : 21 Years

Sex : Female



PID : 555

Apt ID : 2025252

Ref. By : Dr. Hiren Shah

**Registered on:**

02:31 PM 02 Dec, 2X

**Reported on:**

04:35 PM 02 Dec, 2X

## X RAY ELBOW JOINT

**VIEW : AP/LATERAL VIEW**

- Proximal radio-ulnar and elbow joint are normal.
- No e/o fracture or periosteal reaction seen.
- No osteolytic or sclerotic lesions.
- Soft tissue shadow appears normal.

### IMPRESSION

No abnormality detected.



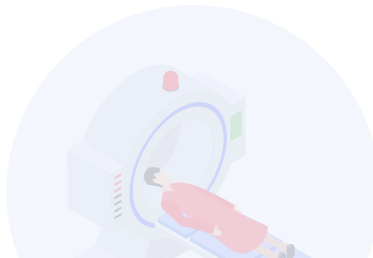

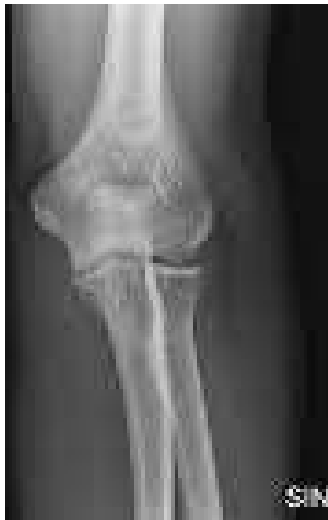

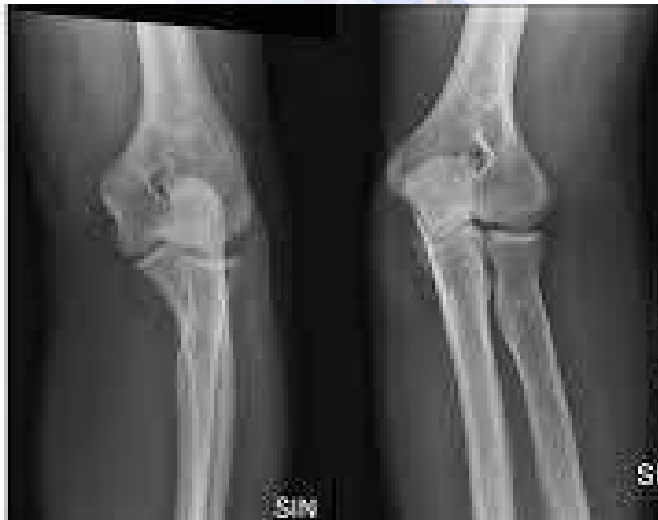

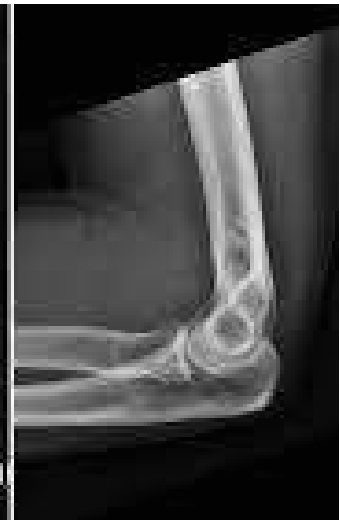

Thanks for Reference

\*\*\*\*End of Report\*\*\*\*

*H. Otatub*

**Radiologic Technologists**  
(MSC, PGDM)

*Dr. Payal Shah*

**Dr. Payal Shah**  
(MD, Radiologist)

*Dr. Vimal Shah*

**Dr. Vimal Shah**  
(MD, Radiologist)

